



## CARDIORISK AAA SCREENING

Patient Name: PERDUE, DEREK Date: 03-26-2025

DOB: 07/01/1981 Sex: M

Referring Provider: AMY BASS

Vascular Technician: TIFANY DOUGLAS

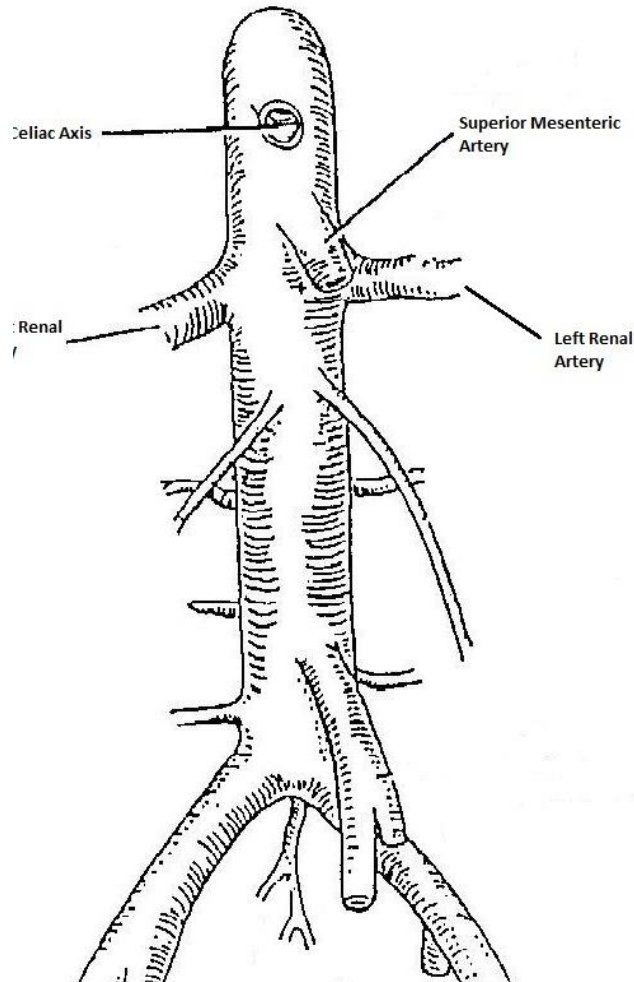

### Aorta Prox

1.8 cm Trans X 1.8 cm AP

### Aorta Mid

1.6 cm Trans X 1.6 cm AP

### Aorta Distal

1.5 cm Trans X 1.5 cm AP

Comments: No Abdominal Aortic Dilatation / Aneurysm was identified in the submitted images. No plaque was identified in the submitted images.



